CORRECTION Open Access

Correction to: Hepatic metastatic paraganglioma 12 years after retroperitoneal paraganglioma resection: a case report



Zhao-Ru Dong¹, Yan-Ni Xia², Yue-Yi Zhao³, Rui Wu¹, Kai-Xuan Liu¹, Kai Shi¹, Lun-Jie Yan¹, Cheng-Yu Yao¹, Yu-Chuan Yan¹ and Tao Li^{1*}

Correction to: BMC Gastroenterology https://doi.org/10.1186/s12876-019-1061-6

Following publication of the original article [1], the author reported that their family name was misspelled. The details are as follows:

Incorrect name in the original article:

Rui-Yi Zhao.

Correct name:

Yue-Yi Zhao.

The original article has been corrected.

Author details

¹Department of general surgery, Qilu Hospital, Shandong University, Jinan 250012, People's Republic of China. ²Department of Operating Room, Qilu Hospital, Shandong University, Jinan 250012, China. ³Department of Clinical Laboratory, Shandong First Medical University, Jinan 250012, China.

Published online: 26 August 2019

Reference

 Dong ZR, et al. Hepatic metastatic paraganglioma 12 years after retroperitoneal paraganglioma resection: a case report. BMC Gastroenterology. 2019;19:142. https://doi.org/10.1186/s12876-019-1061-6.

¹Department of general surgery, Qilu Hospital, Shandong University, Jinan 250012, People's Republic of China

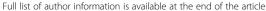



^{*} Correspondence: litao7706@163.com